

**Rosemary Morgan**

Reference

Accession **CR-18-0060689**

Patient **Joan Grange**
D.O.B. **25/10/1935**

NHS No **440 108 1447**
Patient Ref **5239931**

Reason Claudication

Outcome Calcified

Right**Left****Brachial****Common Femoral**

Good

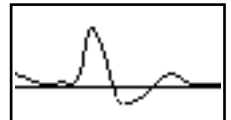

**High Thigh****Low Thigh****Popliteal**

Good

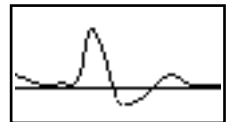

**High Calf****Peroneal****Anterior Tibial**

Good

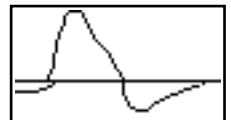

**Posterior Tibial**

Good

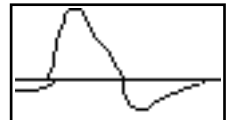

**Dorsalis Pedis****Toe Pressure****Post Exercise****Notes****LEFT LOWER LIMB ARTERIAL DUPLEX**

*Vessel calcification noted throughout.

EIA - patent distally with good triphasic waveforms, PSV 106cm/s.

CFA, PFA origin, SFA and PopA - patent with calcified disease, good triphasic to good biphasic waveforms, PSV 63-120cm/s.

TPT is patent. 3 run-off origins noted.

Assessed by **Sharifa Kiyegga**

Printed on 25/01/2019 at 3:29 pm

Checked by _____



Patient **Joan Grange**
D.O.B. **25/10/1935**

NHS No **440 108 1447**
Patient Ref **5239931**

ATA and PTA - calcified but patent along length, good triphasic waveforms at the ankle, PSV 154 and 62cm/s respectively.

Left resting ABPI attempted, however crural vessels were incompressible due to calcification, systolic pressure >220mmHg.