

**Arterial Lower Limb Duplex**Examined **14/01/2019 11:00**

Page 1 of 2

Gareth Harrison

Reference

Accession **CR-19-0002420**

Patient **Patricia Gordon**
D.O.B. **24/07/1938**

NHS No **440 097 2992**
Patient Ref **3015503**

Reason **Ulceration**Outcome **Calcified****Right****Left****Brachial****Common Femoral****Good**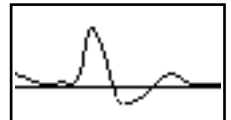 **High Thigh****Low Thigh****Popliteal****Good**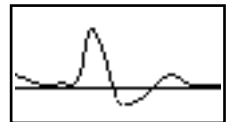 **High Calf****Peroneal****Anterior Tibial****Good**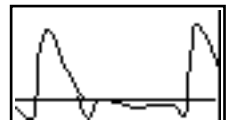 **Posterior Tibial****Good**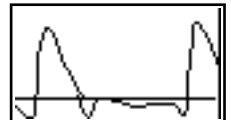 **Dorsalis Pedis****Toe Pressure****Post Exercise****Notes****LEFT LOWER LIMB ARTERIAL DUPLEX**

CFA, PFA origin, SFA and PopA - patent with calcified arterial walls, triphasic waveforms, PSV 52-100cm/s. TPT is patent. 3 run-off origins noted.

ATA and PTA - calcified but appear patent along length, good biphasic waveforms at the ankle, PSV 56-51cm/s.

Left resting ABPI' not performed due to ulceration.

Assessed by **Sharifa Kiyegga**

Printed on 25/01/2019 at 4:12 pm

Checked by _____

**Arterial Lower Limb Duplex**Examined **14/01/2019 11:00**

Page 2 of 2

Reference

Gareth HarrisonAccession **CR-19-0002420**

Patient

Patricia GordonNHS No **440 097 2992**

D.O.B.

24/07/1938Patient Ref **3015503**