

Ultrasonic Angiology

Patient:
Hospital Number:
Address:

Hospital:
Consultant:

Ultrasonic Angiology Department
2nd Floor, Borough Wing,
Guy's Hospital, London SE1 9RT
Tel: 0207 188 6778
Head of Dept: Dr. TS Padayachee

DUPLEX ASSESSMENT LOWER LIMB VENOUS

Date: 05.07.2021

Right leg:

Left leg:

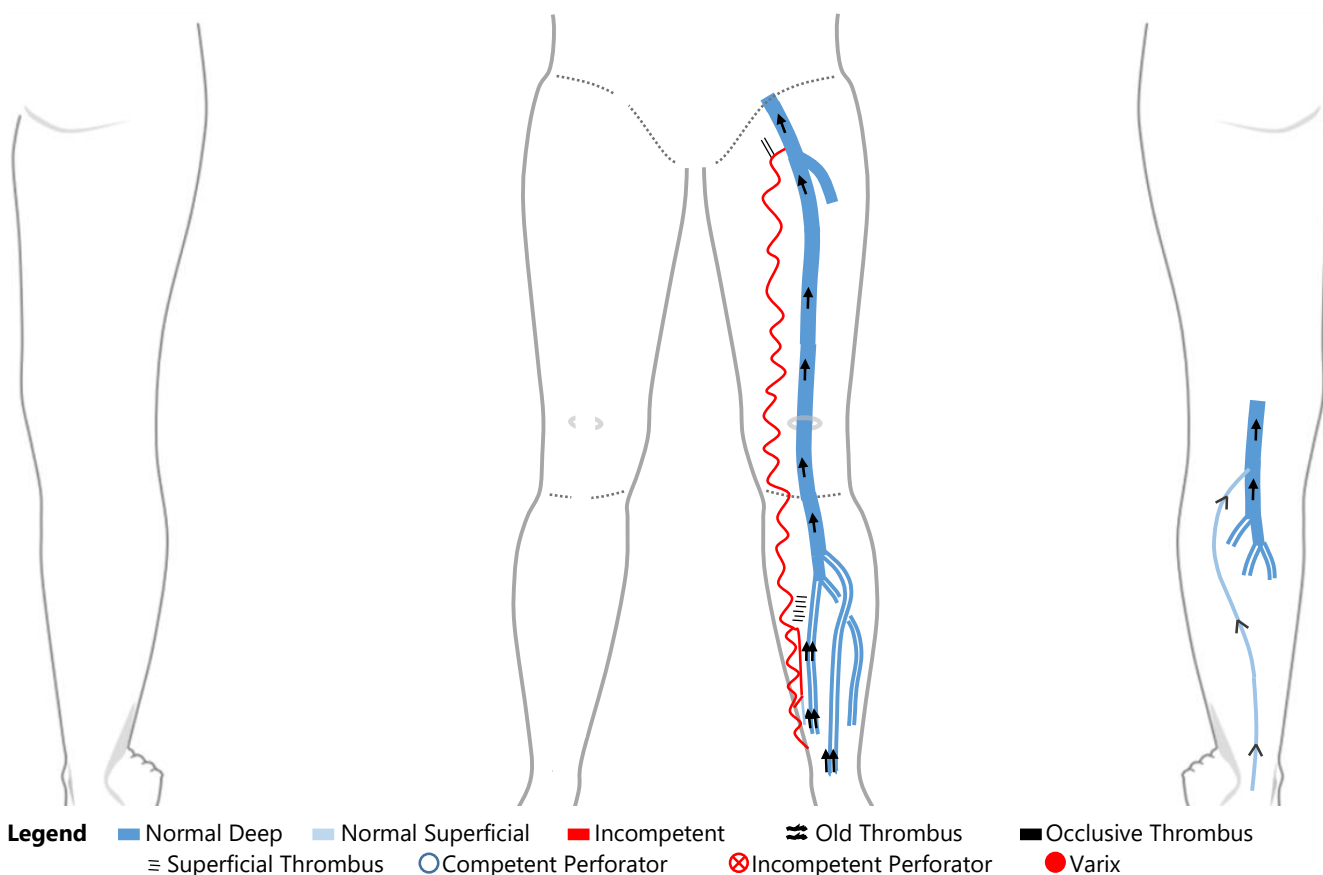

Conclusion:

LEFT LEG

1. LSV not visualised AK, previously stripped. Prominent VV arises from SFJ and travels to ankle level. VV communicates with competent perforator vein just BK. VV reforms incompetent LSV 20cm above ankle level. LSV patent and competent at ankle following communication with VV. LSV calibre 4.2mm in distal calf.
2. CFV, FV, POPV, PTVs, ATVs and SSV patent and competent.

Reported by: L. Smith
Clinical Scientist