

NHS
Guy's and St Thomas'
NHS Foundation Trust

Ultrasonic Angiology Department
2nd Floor, Borough Wing,
Guy's Hospital, London SE1 9RT
Tel: 0207 188 6778
Head of Dept: Dr. TS Padayachee

Head of Dept: Dr. TS Padayachee

Date: 02.07.2021

Left leg:

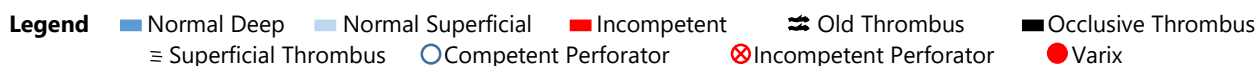

LEFT LEG

1. FV paired. Evidence of old thrombus with mild incompetence (0.8s) at groin detected in single FV. Second FV patent and competent.
2. CFV, paired POPVs, PTVs, ATVs, LSV and SSV patent and competent.

See iliac vein duplex report (02.07.2021) for assessment of (L) iliac vein stents.

Reported by: L. Smith
Clinical Scientist

