

Clinical: Finalise ☒Admin: Finalised ☐ Scribble to CRIS ☐ Shred ☐**CAROTID & VERTEBRAL DUPLEX****ULTRASONIC ANGIOLOGY DEPT.****SCAN DATE:** 10-06-21.ID check: Y/N Consent: Y/N Chaperone: Y/M Infection Risk: Y/N History ☒**Clinical Details:** Pre op CABG**Scan Site:****STH / GUYS**

TCD:	R	L
MCA		
ACA		
PCA		

	R	L
VERTEBRAL	45 Δ	42 Δ 41 Δ
SUBCLAVIAN	108 Δ	131 Δ

RIGHT:ICA

DIAMETER
LENGTH

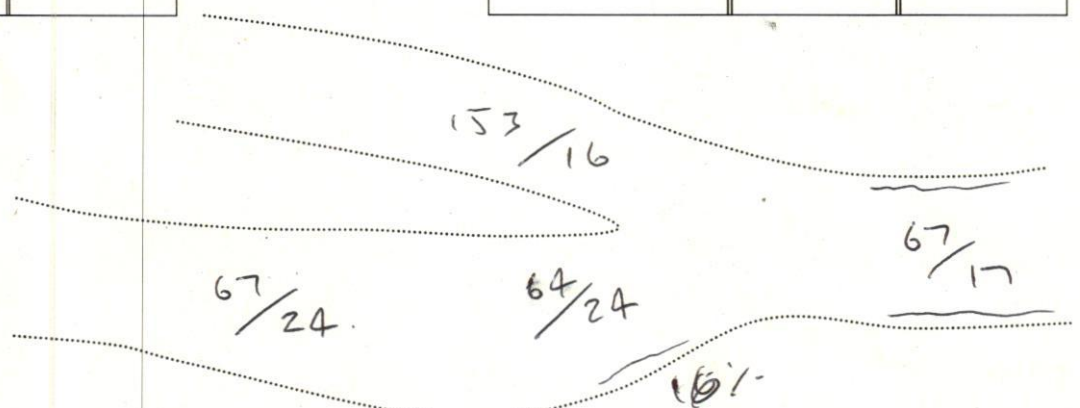

**LEFT:**ICA

DIAMETER
LENGTH

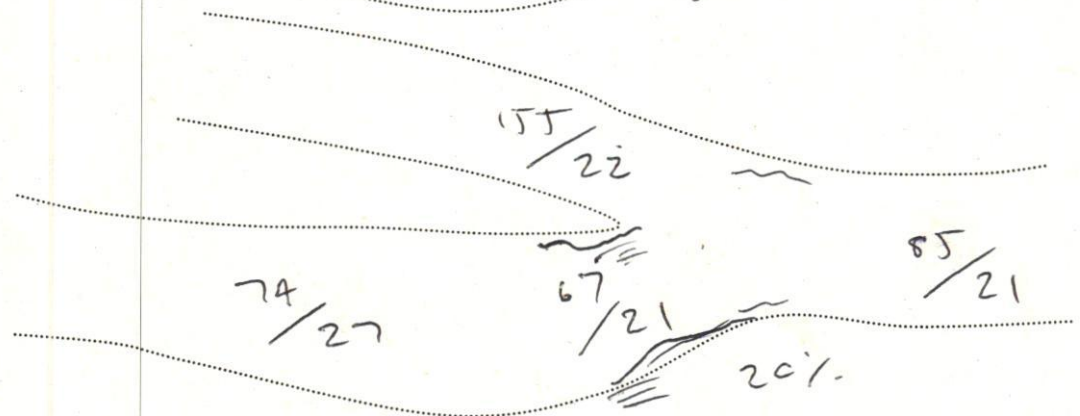

**CONCLUSION:**

Duplex ultrasound demonstrated minor fibrous plaques in the right internal carotid artery and minor fibro-calcified plaque in the left internal carotid artery. Vertebral and subclavian artery waveforms were within normal range.

1. Minor fibrous plaque in (R) ICA, 16-49% (near 16%).
2. Minor fibro-calc. plaque in (L) ICA, 16-49% (near 20%).