

Clinical: Finalise ☐Admin: Finalised ☐ Scribble to CRIS ☐ Shred ☐**CAROTID & VERTEBRAL DUPLEX****ULTRASONIC ANGIOLOGY DEPT.****SCAN DATE:** 29.06.21.

ID check: Y/N

Consent: Y/N

Chaperone: Y/N

Infection Risk: Y/N _____ History ☐**Clinical Details:****Scan Site:****STH / GUYS**

TCD:	R	L
MCA		
ACA		
PCA		

	R	L
VERTEBRAL	68	80
SUBCLAVIAN	186	215 336

RIGHT:ICA DIAMETER
LENGTH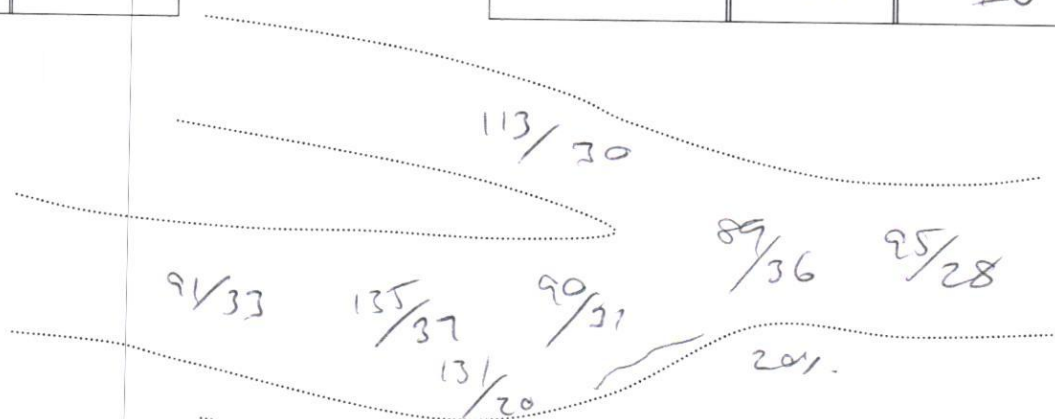**LEFT:**ICA DIAMETER
LENGTH**CONCLUSION:**

1. (L) ICA occluded
2. Minor fibrous plaque (R) ICA, 20%.
3. Bilateral sub stenoses. (R) Mod, (L) Mod to severe