

CAROTID & VERTEBRAL DUPLEX**ULTRASONIC ANGIOLOGY DEPT.****SCAN DATE:** 13.05.21.ID check: ☒ Y/N Consent: ☒ Y/N Chaperone: ☒ Y/N Infection Risk: Y/C ☒ History ☒

Clinical Details: Work up for CABG

Scan Site:

STH GUYS

TCD:	R	L
MCA		
ACA		
PCA		

	R	L
VERTEBRAL	$\Delta 30$	$\Delta 34$
SUBCLAVIAN	$\Delta 117$	$\Delta 97$

RIGHT:ICA

DIAMETER
LENGTH

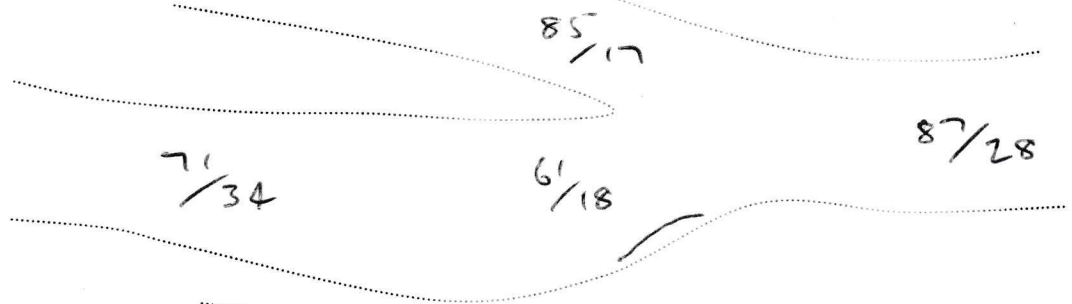

**LEFT:**ICA

DIAMETER
LENGTH

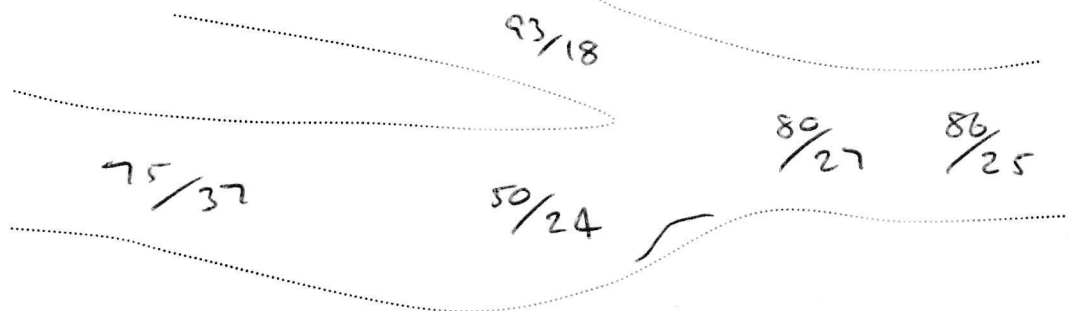

**CONCLUSION:**

Duplex ultrasound demonstrated minor fibrous plaque in bilateral internal carotid arteries. Vertebral and subclavian artery waveforms were within normal range.

1. Minor fibrous plaques in bilateral ICAs, 16-49% (neither 20%).