Reason
Outcome

Routine
Calcified, Mild Disease

Right



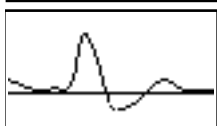

Good



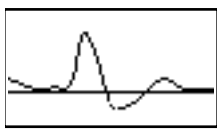

Good



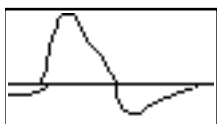

Good



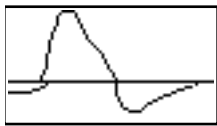

Good

Brachial

Common Femoral

High Thigh

Low Thigh

Popliteal

High Calf

Peroneal

Anterior Tibial

Posterior Tibial

Dorsalis Pedis

Toe Pressure

Post Exercise

Left



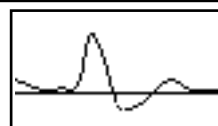

Good



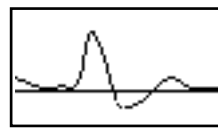

Good



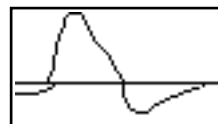

Good



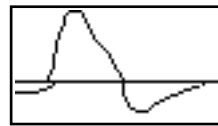

Good

Notes

BILATERAL LOWER LIMB ARTERIAL DUPLEX

RIGHT:

CFA, PFA origin, SFA and PopA - patent with mild to moderate disease and vessel wall calcification, good bi/triphasic waveforms, 38-104cm/s.

TPT is patent.

ATA and PTA - calcified but appears patent at the ankle, biphasic waveforms, 50-37cm/s.

Assessed by Sharifa Kiyegga

Printed on 24/12/2019 at 2:50 am

Checked by



LEFT:

CFA, PFA origin, SFA and PopA - patent with mild to moderate disease and vessel wall calcification, good bi/triphasic waveforms, 73-107cm/s.

TPT is patent.

ATA and PTA - calcified but appears patent at the ankle, biphasic waveforms, 37-39cm/s.

Resting ABPI attempted, however crural vessels were incompressible due vessel walls calcification systolic pressure >220mmHg.