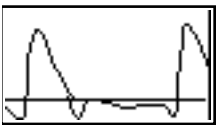






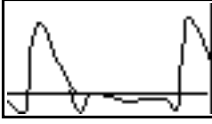




Reason Routine
Outcome Patent

Right		Left	
<div>170</div> <div>1.00</div> <div></div> <div>Good</div>	Brachial	<div>Good</div> <div></div>	
<div></div> <div>Good</div>	Common Femoral	<div>Good</div> <div></div>	
	High Thigh		
	Low Thigh		
<div></div> <div>Good</div> <div>160</div> <div>0.94</div>	Popliteal	<div>Good</div> <div></div>	
<div></div> <div>Good</div>	Anterior Tibial	<div>Good</div> <div></div>	
<div></div> <div>Good</div>	Posterior Tibial	<div>Good</div> <div></div>	
	Dorsalis Pedis		
	Toe Pressure		
	Post Exercise		

Notes

BILATERAL LOWER LIMB ARTERIAL DUPLEX ASSESSMENT

RIGHT

CFA - mild disease with good biphasic waveforms, PSV 90cm/s.

PFA - mild disease with good biphasic waveforms, PSV 57cm/s.

SFA - mild disease with good biphasic waveforms, PSV 78-52cm/s.

POPA - mild disease with good biphasic waveforms, PSV 72cm/s. TPT appears patent with evidence of two vessel run-off.

Assessed by Rachel Johnson

Printed on 13/06/2019 at 10:53 am

Checked by

ATA/PTA - patent with good biphasic waveforms, PSV 55cm/s and 20cm/s respectively.

LEFT

CFA - mild disease with good biphasic waveforms, PSV 78cm/s.

PFA - mild disease with good biphasic waveforms, PSV 48cm/s.

SFA - mild disease with good biphasic waveforms, PSV 78-54cm/s.

POPA - mild disease with good biphasic waveforms, PSV 51cm/s. TPT appears patent with evidence of two vessel run-off.

ATA/PTA - patent with good biphasic waveforms, PSV 46cm/s and 35cm/s respectively.

Resting ABPIs are within normal limits with no reduction post foot-flex exercise.

CONCLUSION: No evidence of any significant right or left lower limb arterial disease identified from this assessment.