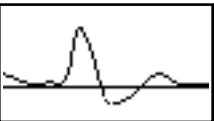
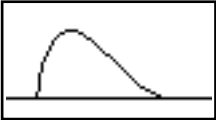

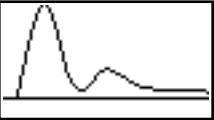


Reason Graft vein
Outcome Widely patent

Right		Left
<div style="display: flex; justify-content: space-between; margin-bottom: 5px;"> <div style="border: 1px solid black; padding: 2px 10px;">130</div> <div style="border: 1px solid black; padding: 2px 10px;">1.00</div> </div> <div style="border: 1px solid black; width: 100px; height: 50px; margin-bottom: 5px; position: relative;">  </div> <div style="border: 1px solid black; padding: 2px 10px;">Good</div>	Brachial Common Femoral High Thigh Low Thigh Popliteal High Calf Peroneal	<div style="border: 1px solid black; width: 100px; height: 50px; margin-bottom: 5px; position: relative;">  </div>
<div style="border: 1px solid black; width: 100px; height: 50px; margin-bottom: 5px; position: relative;">  </div> <div style="border: 1px solid black; padding: 2px 10px;">Good</div>	Anterior Tibial Posterior Tibial	<div style="border: 1px solid black; padding: 2px 10px;">Slightly Reduced</div> <div style="display: flex; justify-content: space-between; margin-top: 5px;"> <div style="border: 1px solid black; padding: 2px 10px;">75</div> <div style="border: 1px solid black; padding: 2px 10px;">0.58</div> </div>
<div style="border: 1px solid black; width: 100px; height: 50px; margin-bottom: 5px; position: relative;">  </div> <div style="border: 1px solid black; padding: 2px 10px;">Good</div> <div style="display: flex; justify-content: space-between; margin-top: 5px;"> <div style="border: 1px solid black; padding: 2px 10px;">140</div> <div style="border: 1px solid black; padding: 2px 10px;">1.08</div> </div>	Dorsalis Pedis Toe Pressure Post Exercise	

Notes

RIGHT LOWER LIMB ARTERIAL GRAFT SURVEILLANCE SCAN
 *Right fem-pop vein graft.

CFA - appears patent with mild disease and good triphasic waveforms, PSV 224cm/s.
 PFA - severe disease identified at the origin with velocities increasing to, PSV 458cm/s.

Proximal anastomosis appears patent with good triphasic waveforms, PSV 121cm/s.
 Graft appears patent with good triphasic waveforms PSV 89-91cm/s.

Assessed by Rachel Johnson

Printed on 13/06/2019 at 10:10 am

Checked by

Distal anastomosis appears patent with good triphasic waveforms, PSV 92cm/s.

POPA - mild diffuse disease noted with good triphasic waveforms, PSV 123cm/s. TPT appears patent with evidence of 3 vessel run-off origins identified.

ATA - appears patent with good biphasic waveforms, PSV 78cm/s.

PTA - appears patent with good mono/triphasic waveforms PSV 164cm/s.

Resting ABPI is good and remains within acceptable limits following a one minute foot flex exercise challenge.

CONCLUSION: Graft appears patent.

