

**Vascular lab report**

**Assessed by:** Emily Blake (CVS)

Name: [REDACTED]	Hospital No: [REDACTED]	Date of Exams: 5/3/2019
DOB: [REDACTED]	NHS No: [REDACTED]	Ip/Op: OP
Referral: [REDACTED]	Hospital Site: QEH	

Clinical Indications: bilateral spider veins and VVS ? symptomatic.

**Left Lower Limb – Venous Insufficiency scan –**

Left leg: Posterior view

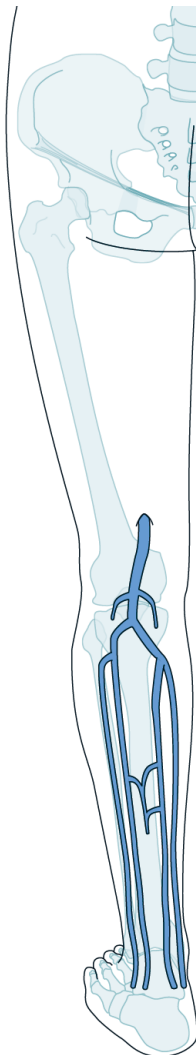

Left leg: Anterior view

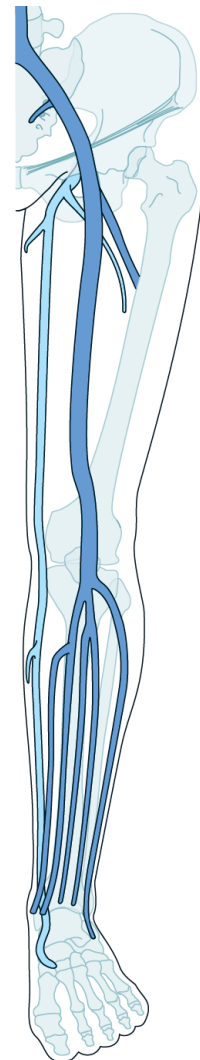

Reflux/  
Incompetence



Superficial  
veins



Deep  
veins



Chronic  
DVT scarring

---

**Report:**

SFJ, GSV and SSV are patent and competent.  
All deep veins are patent and competent.  
No DVT.  
No incompetent perforators.

---

**Conclusion:**

No venous insufficiency.

---