

Vascular lab report

Assessed by: Emily Blake

Name: [REDACTED]	Hospital No: [REDACTED]	Date of Exams: 01/03/2019
DOB: [REDACTED]	NHS No: 4[REDACTED]	Ip/Op: op one-stop
Refer: [REDACTED]	Hospital Site: UHL	

Clinical Indications: Primary VVs

Lower Limb – Venous Insufficiency scan [Both] – Normal

Anterior view

Posterior view

Deep and superficial veins are patent and competent.

No scarring or DVT.

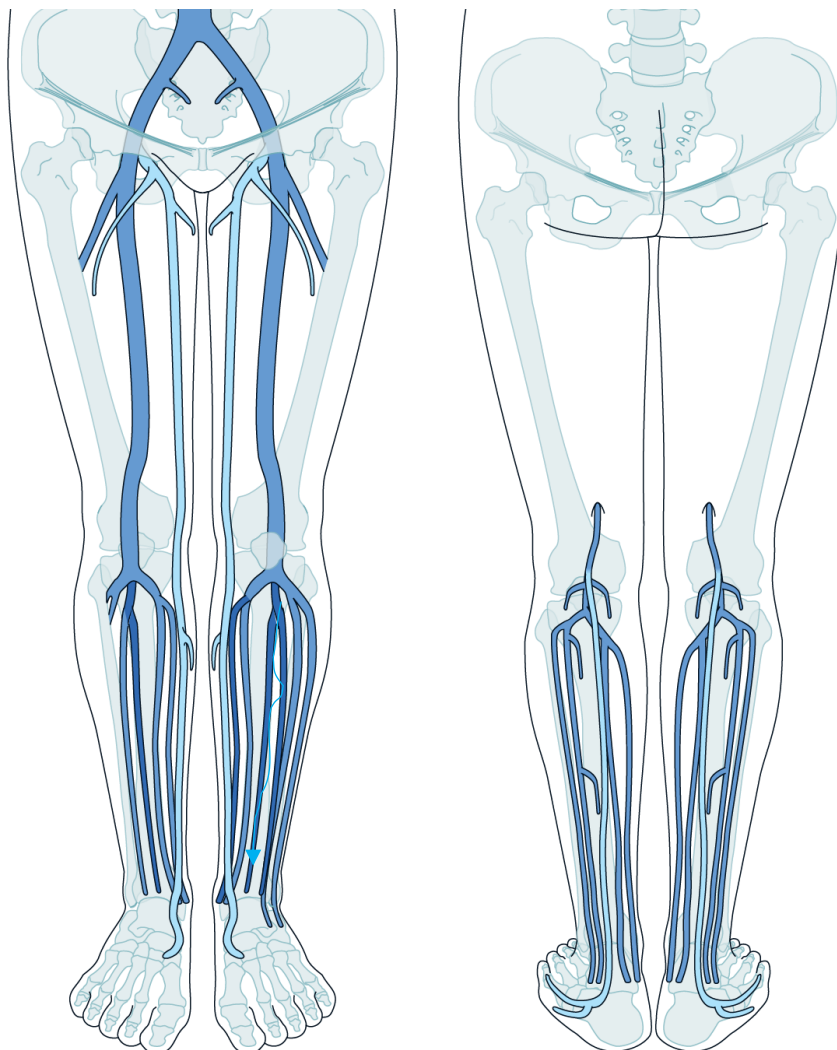

Arrow down and red colour denotes reflux



Competent superficial vein



Competent deep vein



Deep vein scarring

Report:

Both the right and left SFJ, GSV, SPJ and SSV are patent and competent.
All deep veins are patent and competent. No scarring or DVT to note.

Conclusion:

No deep or superficial vein incompetence.
