

Vascular lab report
Assessed by: Emily Blake (CVS)

Name	Hospital No	Date of Exams: 14/03/2019
DOB:	NHS No:	Ip/Op: IP
Refer	Hospital Site: UHL	

Clinical Indications: Extensive Foot Ulcers - Both legs, T2DM - poorly controlled, CKD, HTN, Reviewed by Podiatrist Sarah, triphasic pulses felt, wants to be sure that we're not missing any venous element.

Lower Limb – Arterial Duplex [Both]
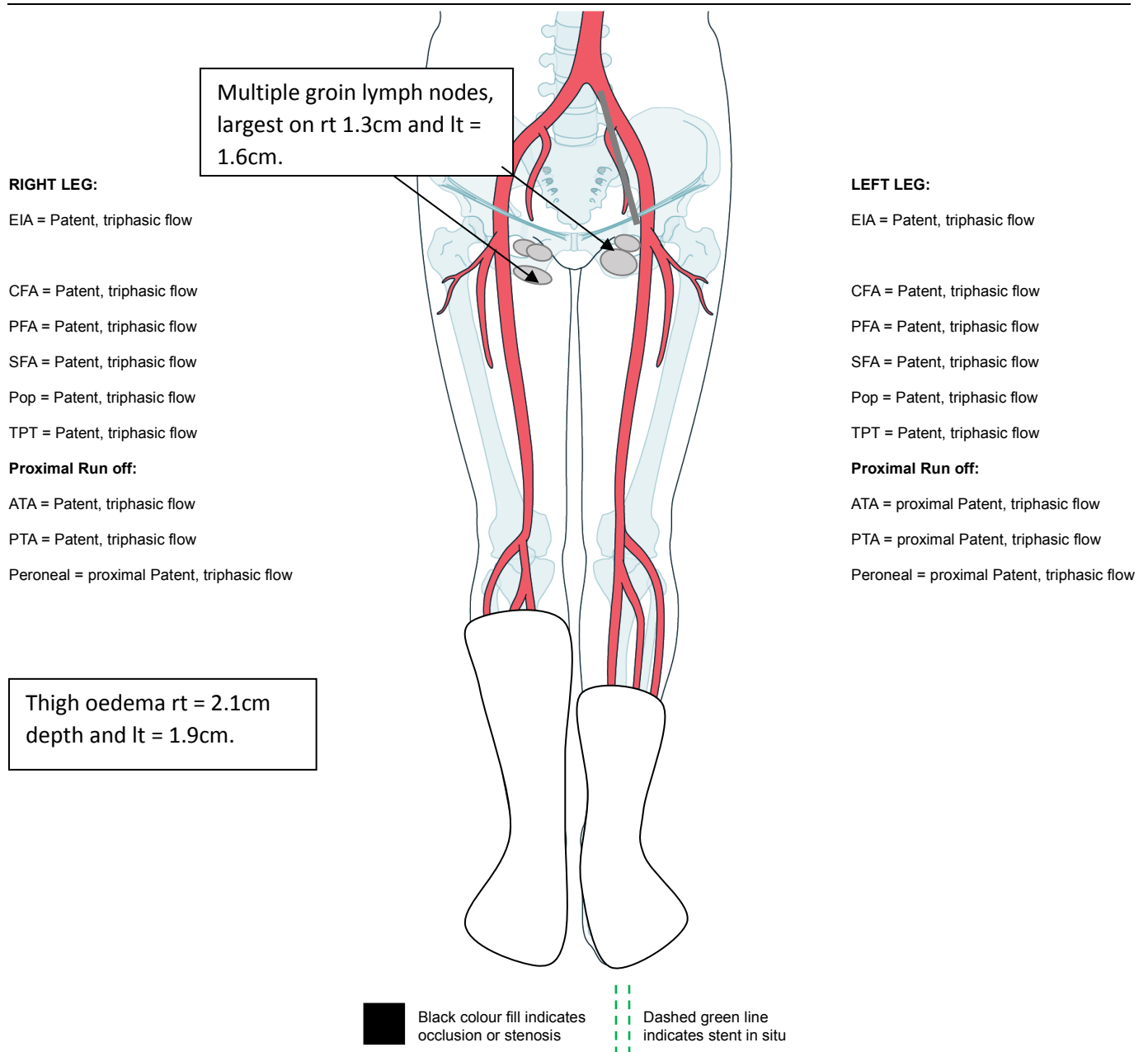

Report:

Distal aorta and right iliac arteries are patent with triphasic flow.
Proximal aorta and Left iliac arteries not seen due to overlying bowel gas.

Mild amount of free fluid noted within the LIF = 2.0cm depth.

Multiple lymph nodes noted within both groins + oedema noted throughout the soft tissues of both thighs.

Right / Left leg leg:

CFA, PFA origin, FA, POPA, TPT and proximal AT, PT and PEROA are all patent with triphasic flow. No stenosis. Unable to assess calf arteries further due to condition of legs / ulceration / bandaging.

Fem-pop veins are patent and competent. No scarring or gross reflux to note.

Crural veins not able to assess due to the limitations.

GSV is mildly dilated (3-4mm) but no reflux to note ? due to current foot condition / state or leg.

Proximal SSV is patent with no gross reflux.

Conclusion:

No PAD to note.

No gross venous insufficiency (GSVs mildly dilated ? due to current condition of legs / feet).

Mild amount of free fluid noted within the LIF.

Multiple groin lymph nodes with soft tissue oedema noted throughout both thighs (R>L).
